

FABRIZIO GALIMBERTI, MD, PhD

Cleveland Clinic Lerner College of Medicine of Case  
Western Reserve University, Cleveland, OH

NATASHA A. MESINKOVSKA, MD, PhD

Department of Dermatology and Dermatopathology,  
University of California Irvine

# Skin findings associated with nutritional deficiencies

## ABSTRACT

Certain vitamin and mineral deficiencies may be recognized by their cutaneous signs. This case-based article reviews deficiencies of zinc and vitamins A, B<sub>2</sub>, B<sub>3</sub>, B<sub>6</sub>, and C, discussing their consequences and skin findings.

## KEY POINTS

Although nutritional deficiencies are relatively uncommon in the general population, certain groups have a higher risk, including infants, pregnant women, alcoholics, vegetarians, persons of poor socioeconomic status, and patients on dialysis, on certain medications, or with a history of malabsorption or gastrointestinal surgery.

Often, patients present with more than one deficiency.

Zinc deficiency can result from either inadequate diet or impaired absorption, which can be acquired or inherited.

The classic manifestations of vitamin C deficiency are scurvy and Barlow disease, also known as infantile scurvy.

Manifestations of vitamin A deficiency include night-blindness, dry eyes, and phrynoderma ("toad skin").

The B-complex vitamins are linked. Vitamin B<sub>2</sub> (riboflavin) deficiency usually coexists with other deficiencies, and riboflavin is involved in the metabolism of other B vitamins including B<sub>3</sub>, B<sub>6</sub>, B<sub>9</sub> (folate), and B<sub>12</sub>.

ALTHOUGH VITAMIN AND MINERAL deficiencies are relatively uncommon in the United States and other developed countries, physicians must be alert to them, particularly in specific populations such as infants, pregnant women, alcoholics, vegetarians, people of lower socioeconomic status, and patients on dialysis, on certain medications, or with a history of malabsorption or gastrointestinal surgery. The skin is commonly affected by nutritional deficiencies and can provide important diagnostic clues.

This article reviews the consequences of deficiencies of zinc and vitamins A, B<sub>2</sub>, B<sub>3</sub>, B<sub>6</sub>, and C, emphasizing dermatologic findings.

## ZINC DEFICIENCY

### Case: A colon cancer patient on total parenteral nutrition

A 65-year-old woman who had been on total parenteral nutrition for 4 months after undergoing surgical debulking for metastatic colon cancer was admitted for evaluation of a rash on her face and extremities and failure to thrive. The rash had started 10 days earlier as small red papules and vesicles on the forehead and progressed to cover the forehead and lips. She had been prescribed prednisone 20 mg daily, but the condition had not improved.

Physical examination revealed numerous violaceous papules, plaques, and vesicles on her face, legs, and feet (**Figure 1**). The vesicles were tender to touch and some were crusted. Biopsy of a lesion on her leg revealed psoriasisiform dermatitis with prominent epidermal pallor and necrosis (**Figure 2**), suggestive of a nutritional deficiency.

Blood testing revealed low levels of alka-



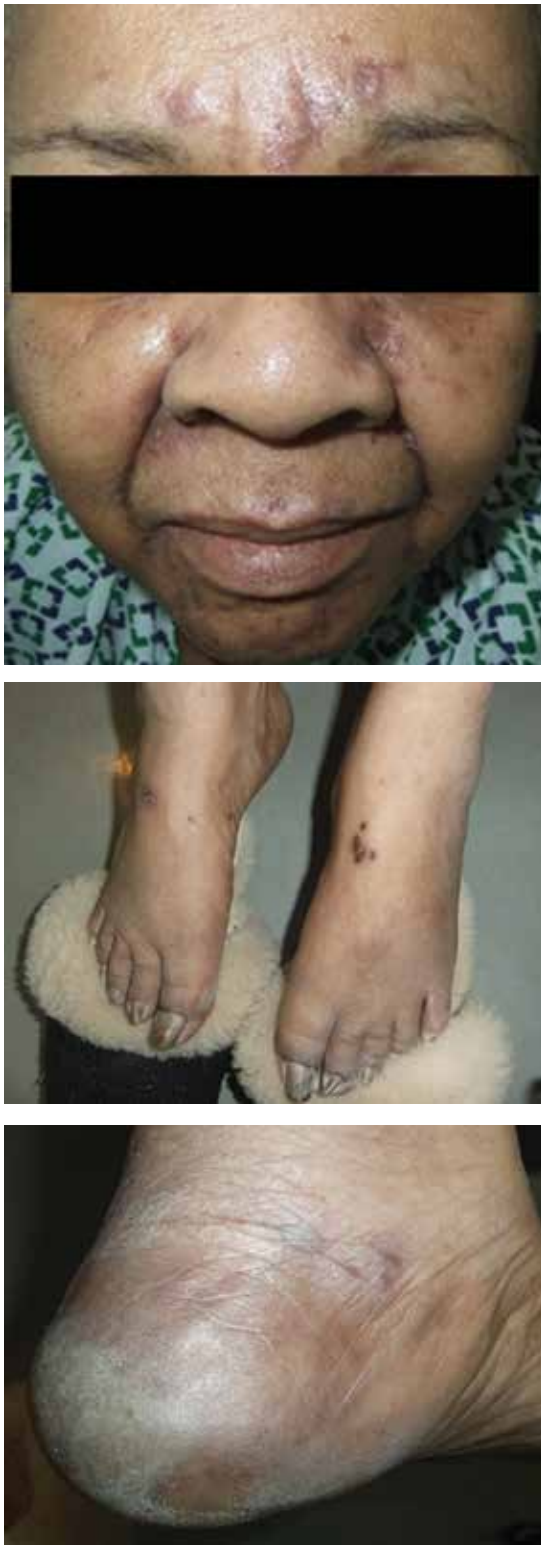

**FIGURE 1.** Violaceous papules, plaques, and vesicles on the face and feet of a 65-year-old woman on total parenteral nutrition for the past 4 months.

line phosphatase and zinc. She was started on zinc supplementation (3 mg/kg/day), and her cutaneous lesions improved within a month, confirming the diagnosis of zinc deficiency.

**Zinc is an essential trace element**

Zinc is an essential trace element required for function of many metalloproteases and transcription factors involved in reproduction, immunology, and wound repair. Additionally, its antioxidant properties help prevent ultraviolet radiation damage.<sup>1</sup>

The recommended dietary allowance (RDA) for zinc is 11 mg/day for men and 8 mg/day for women, with higher amounts for pregnant and lactating women.<sup>1</sup> The human body does not store zinc, and meat and eggs are the most important dietary sources.<sup>1</sup>

The normal plasma zinc level is 70 to 250 µL/dL, and hypozincemia can be diagnosed with a blood test. For the test to be accurate, zinc-free tubes should be used, anticoagulants should be avoided, the blood should not come into contact with rubber stoppers, and blood should be drawn in the morning due to diurnal variation in zinc levels. Additionally, zinc levels may be transiently low secondary to infection. Thus, the clinical picture, along with zinc levels, histopathology, and clinical response to zinc supplementation are necessary for the diagnosis of zinc deficiency.<sup>2</sup>

Since zinc is required for the activity of alkaline phosphatase (a metalloenzyme), serum levels of alkaline phosphatase correlate with zinc levels and can be used as a serologic marker for zinc levels.<sup>3</sup>

Zinc deficiency is a worldwide problem, with a higher prevalence in developing countries. It can result from either inadequate diet or impaired absorption, which can be acquired or inherited.

**Clinical forms of zinc deficiency**

**Acrodermatitis enteropathica**, an inherited form of zinc deficiency, is due to a mutation in the *SLC39A4* gene encoding a zinc uptake protein.<sup>4</sup> Patients typically present during infancy a few weeks after being weaned from breast milk. Clinical presentations include diarrhea, periorificial (eg, around the mouth) and acral dermatitis, and alopecia, although only 20% of patients have all these findings at presentation.<sup>5</sup> Occasionally, diaper rash, pho-

tosensitivity, nail dystrophy, angular stomatitis, conjunctivitis, blepharitis, and growth retardation are observed. Serum levels of zinc and alkaline phosphatase are low.<sup>5</sup> Clinical and serologic markers improve within 2 to 3 weeks with oral zinc supplementation (2–3 mg/kg/day).

**Acquired forms** of zinc deficiency are linked to poor socioeconomic status, diet, infections, renal failure, pancreatic insufficiency, cystic fibrosis, and malabsorption syndromes.<sup>1,6,7</sup> Cutaneous findings in acquired cases of zinc deficiency are similar to those seen in acrodermatitis enteropathica. Periorificial lesions are a hallmark of this condition, and angular cheilitis is an early manifestation. Eczematous annular plaques typically develop in areas subjected to repeated friction and pressure and may evolve into vesicles, pustules, and bullae.<sup>2</sup> On biopsy study, lesions are characterized by cytoplasmic pallor, vacuolization, and necrosis of keratinocytes, which are common findings in nutritional deficiencies.<sup>8</sup> Dystrophic nails, structural hair changes, and diminished growth of both hair and nails have been reported.<sup>2</sup>

Cutaneous lesions due to hypozincemia respond quickly to zinc supplementation (1–3 mg/kg/day), usually without permanent damage.<sup>2</sup> However, areas of hypo- and hyperpigmentation may persist.

## ■ VITAMIN C DEFICIENCY

### Case: A lung transplant recipient on peritoneal dialysis

A 59-year-old bilateral lung transplant patient with a history of chronic kidney disease on peritoneal dialysis for the past 2 years was admitted for peritonitis. He had developed tender violaceous papules and nodules coalescing into large plaques on his arms and perifollicular purpuric macules on both legs 3 days before admission (**Figure 3**). The lesions were painful to the touch, and some bled at times. Tender gums, bilateral edema, and corkscrew hair were also noted (corkscrew hair is shown in another patient in **Figure 4**).

Biopsy of a lesion on the forearm was consistent with lymphangiectasia secondary to edema. Staining for bacteria and fungi was negative.

Serologic investigation revealed low vita-



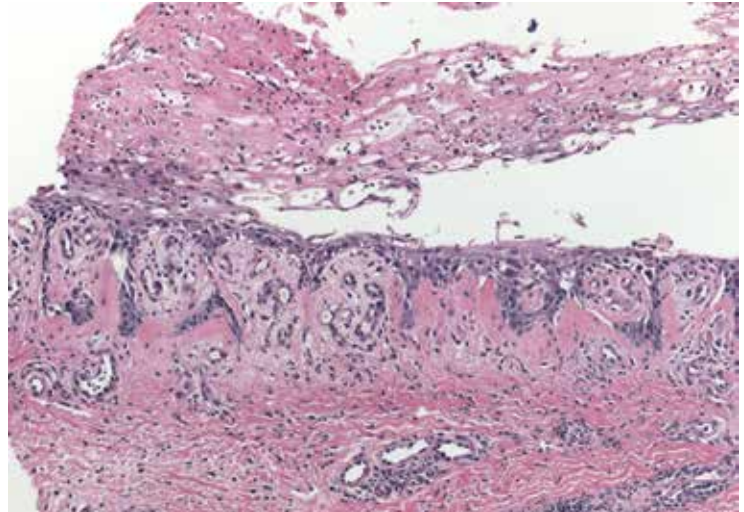

**FIGURE 2.** Hematoxylin and eosin staining of a punch biopsy of a leg lesion in the patient in **Figure 1**. Hyperkeratosis and superficial epidermal necrosis with prominent pallor and vacuolization can be seen. There is perivascular mixed inflammatory cell infiltrate with lymphocytes and neutrophils but no eosinophils in the dermis.

min C serum levels (7  $\mu\text{mol/L}$ , reference range 23–114  $\mu\text{mol/L}$ ). Supplementation with 1 g/day of vitamin C was started and resulted in gradual improvement of the purpura. The patient died 4 months later of complications of comorbidities.

### An important antioxidant

Vitamin C, or ascorbic acid, is an important antioxidant involved in the synthesis of tyrosine, tryptophan, and folic acid and in the hydroxylation of glycine and proline, a required step in the formation of collagen.<sup>9</sup> Humans cannot synthesize vitamin C and must acquire it in the diet.<sup>9</sup> Plants are the most important dietary sources.<sup>9</sup> Although vitamin C is generally not toxic and its metabolites are renally cleared, diarrhea and other gastrointestinal disturbances can occur if large amounts are ingested.<sup>10</sup>

Vitamin C deficiency is rare in developed countries and is linked to malnutrition. Risk factors include alcoholism, severe psychiatric illness, anorexia, and low socioeconomic status. Moreover, multiple conditions including stress, viral illness, smoking, fever, and use of antibiotics lead to diminished vitamin C bioavailability.<sup>9</sup> Patients on dialysis are at increased risk of vitamin C deficiency since it is lost during the process.<sup>11</sup>

**Skin lesions from low zinc respond rapidly to supplementation, but hypo- and hyperpigmentation may persist**





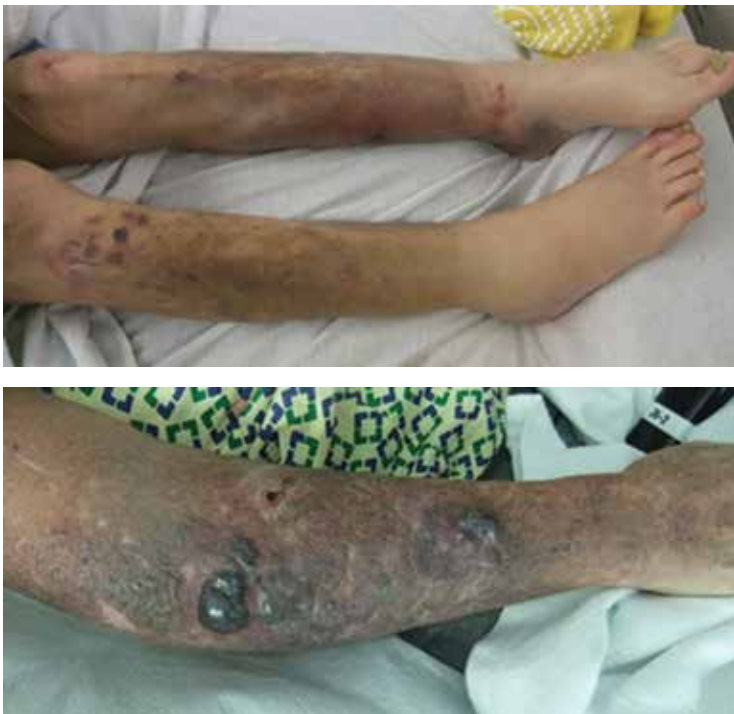

**FIGURE 3.** Purpuric macules and plaques on forearm and legs of a 59-year-old man on dialysis for the past 2 years.

**The recommended dietary allowance for vitamin C is much higher than the amount needed to prevent scurvy**

The RDA for vitamin C is 90 mg for men and 75 mg for women, with higher requirements during pregnancy and lactation.<sup>12</sup> This is much higher than the amount needed to prevent scurvy, 10 mg/day.<sup>13</sup>

**Scurvy is the classic manifestation**

The classic manifestations of vitamin C deficiency are scurvy and Barlow disease, also known as infantile scurvy.

Early manifestations of vitamin C deficiency such as fatigue, mood changes, and depression appear after 1 to 3 months of inadequate intake.<sup>13</sup> Other manifestations are anemia, bone pain, hemorrhage into joints, abnormal vision, and possibly osteoporosis.

Cutaneous findings are a hallmark of scurvy. Follicular hyperkeratosis with fragmented corkscrew hair and perifollicular hemorrhages on posterior thighs, forearms, and abdomen are pathognomonic findings that occur early in the disease.<sup>13</sup> The cutaneous hemorrhages can become palpable, particularly in the lower limbs. Diffuse petechiae are a later finding along with ecchymosis, particularly in pressure sites such as the buttocks.<sup>13</sup> “Woody edema” of the legs with ecchymosis, pain, and limited motion can

also arise.<sup>14</sup> Nail findings including koilonychia and splinter hemorrhages are common.<sup>13,14</sup>

Vitamin C deficiency results in poor wound healing with consequent ulcer formation due to impaired collagen synthesis. Hair abnormalities including corkscrew and swan-neck hairs are common in scurvy due to vitamin C’s role in disulfide bond formation, which is necessary for hair synthesis.<sup>13</sup>

Scurvy also affects the oral cavity: gums typically appear red, swollen, and shiny earlier in the disease and can become black and necrotic later.<sup>13</sup> Loosening and loss of teeth is also common.<sup>13</sup>

Scurvy responds quickly to vitamin C supplementation. Patients with scurvy should receive 1 to 2 g of vitamin C daily for 2 to 3 days, 500 mg daily for the next week, and 100 mg daily for the next 1 to 3 months.<sup>15</sup> Fatigue, pain, and confusion usually improve in the first 24 hours of treatment, cutaneous manifestations respond in 2 weeks, and hair within 1 month. Complete recovery is expected within 3 months on vitamin C supplementation.<sup>15</sup>

**VITAMIN A DEFICIENCY**

**Case: A girl with short-bowel syndrome on total parenteral nutrition**

A 14-year-old girl who had been on total parenteral nutrition for the past 3 years due to short-bowel syndrome was admitted for evaluation for a second small-bowel transplant. She complained of dry skin and dry eyes. She was found to have rough, toad-like skin with prominent brown perifollicular hyperkeratotic papules on buttocks and extremities (Figure 5). Additionally, corkscrew hairs were noted. Physical examination was consistent with phrynoderma.

Blood work revealed low levels of vitamin A (8 µg/dL, reference range 20–120 µg/dL) and vitamin C (20 µmol/L, reference range 23–114 µmol/L). After bowel transplant, her vitamin A levels normalized within 2 weeks and her skin improved without vitamin A supplementation.

**Essential for protein synthesis**

Vitamin A is a group of fat-soluble isoprenoids that includes retinol, retinoic acid, and beta-carotene. It is stored in hepatic stellate cells, which can release it in circulation for distribution to peripheral organs when needed.<sup>16</sup>

Vitamin A is essential for protein synthesis in the eye and is a crucial component of phototransduction.<sup>17</sup> It is also an important modulator of the immune system, as it enhances cytotoxicity and proliferation of T cells while suppressing B-cell proliferation.<sup>18</sup> Additionally, vitamin A plays an important role in the skin, where it promotes cell mitosis and increases epithelial thickness, the number of Langerhans cells, and glycosaminoglycan synthesis.<sup>19–21</sup>

### Deficiency associated with malabsorption, liver disease, small-bowel surgery

Vitamin A deficiency is rare in developed countries overall, but it is associated with malabsorption, liver disease, and small-bowel surgery.<sup>22</sup> Indeed, 4 years after undergoing bariatric surgery, 69% of patients in one series had deficiencies in vitamin A and other fat-soluble vitamins.<sup>23</sup> The typical manifestations are nyctalopia (night blindness) and xerophthalmia (inability to produce tears).

**Phrynoderma**, or “toad skin,” is a cutaneous manifestation of vitamin A deficiency. The association between phrynoderma and vitamin A deficiency was established in 1933 when prisoners in Africa with nyctalopia, xerophthalmia, and phrynoderma showed improvement in all three conditions when treated with cod oil, which is rich in vitamin A.<sup>24</sup>

Phrynoderma is characterized by dry, hyperkeratotic papules with central intrafollicular plugs projecting from hair follicles.<sup>25</sup> The lesions are typically symmetrically distributed on the face, the skull, and the extensor surfaces of the shoulders, buttocks, and extremities, but they can extend to the entire body in severe cases.<sup>25</sup> They typically get better with improved nutrition.

Evidence is mounting to suggest phrynoderma is a cutaneous manifestation of diverse nutritional deficiencies, not just vitamin A. For example, some children with phrynoderma have normal levels of vitamin A,<sup>26</sup> and a trial showed that patients with phrynoderma benefited from intramuscular injections of either vitamin A or vitamin B complex, particularly when also treated with topical keratolytics.<sup>27</sup> Thus, patients who present with the typical lesions of phrynoderma should be screened for nutritional deficiencies beyond vitamin A.



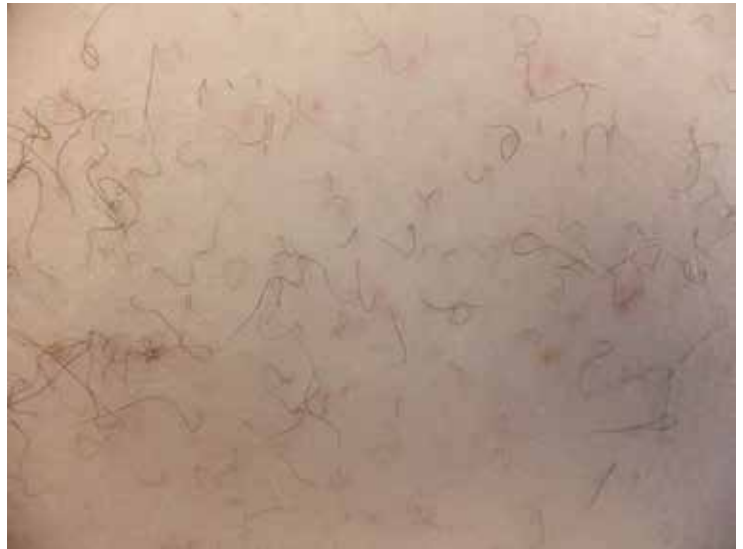

**FIGURE 4.** Corkscrew hairs on the abdomen of a 50-year-old man with a history of type 1 diabetes mellitus and kidney and pancreas transplant.



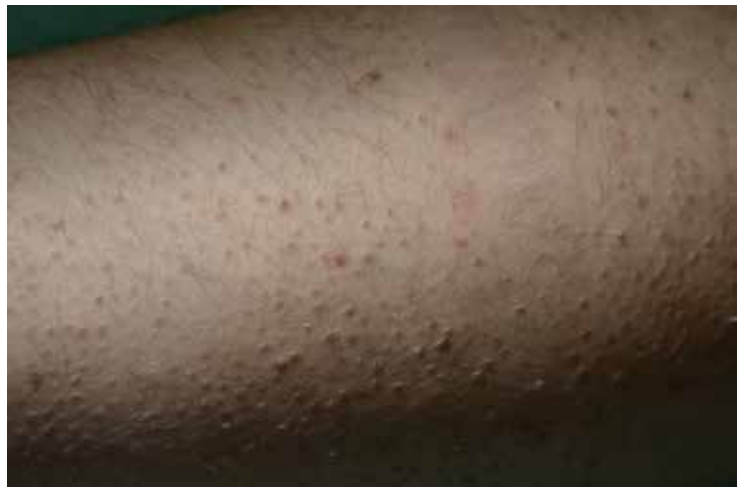

**FIGURE 5.** Diffuse hyperkeratotic follicular papules on a 14-year-old girl on total parenteral nutrition for the past 3 years.

## VITAMIN B<sub>6</sub> DEFICIENCY

### Case: A woman with sepsis

A 62-year-old woman with a 4-year history of unspecified dermatitis, intertriginous rashes, and skin ulcerations with polymicrobial infections was admitted for sepsis. She reported that her rash had worsened over the previous 2 weeks. Physical examination revealed generalized xerosis, an inflamed bright red tongue with atrophy of distal papillae, and red painful



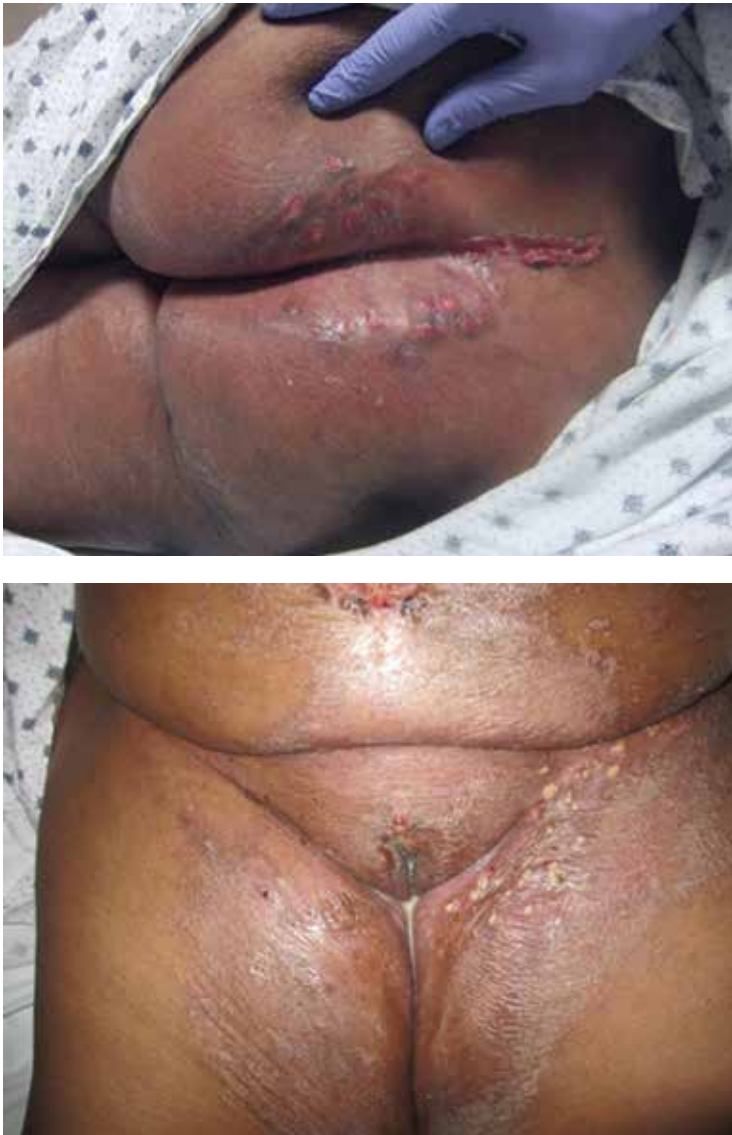

**FIGURE 6.** A 62-year-old woman with a long history of skin ulcerations with polymicrobial infections presented with generalized xerosis and red painful erosions in intertriginous areas, the result of vitamin B<sub>6</sub> deficiency.

erosions in intertriginous areas (**Figure 6**).

Blood testing revealed low levels of vitamin B<sub>2</sub> (< 5.0 nmol/L, reference range 6.2–39 nmol/L) and vitamin B<sub>6</sub> (3.1 nmol/L, reference range 20–125 nmol/L). She was started on supplementation with vitamin B<sub>6</sub> 50 mg/day and vitamin B<sub>2</sub> 200 mg/day, and her dermatitis and ulcers improved.

**Pyridoxine and its derivatives**

Pyridoxine and its derivatives are collectively known as vitamin B<sub>6</sub>. Vitamin B<sub>6</sub> can be stored

throughout the body, particularly in muscle and the liver, whereas its oxidized version is excreted mostly in the urine.<sup>28,29</sup> Vitamin B<sub>6</sub> serves as a cofactor to more than 140 enzymes, it is required for tryptophan metabolism and synthesis of nicotinic acid, and it is a cofactor for alanine aminotransferase and aspartate aminotransferase.<sup>28,29</sup>

Vitamin B<sub>6</sub> deficiency is rare in the general population. The median daily intake is 2 mg/day for men and 1.5 mg/day for women, whereas the RDA for adults is 1.3 mg/day. No signs of vitamin B<sub>6</sub> deficiency have been noted at intakes greater than 0.5 mg/day in clinical studies.<sup>28</sup>

However, chronic alcoholism poses a high risk of this deficiency because it decreases the intake of vitamin B<sub>6</sub> and decreases the ability of the liver to store it. Additionally, patients with eclampsia or preeclampsia or who are on dialysis have higher vitamin B<sub>6</sub> requirements.<sup>28</sup> Certain medications are also associated with a low vitamin B<sub>6</sub> level, in particular the antituberculosis medication isoniazid, penicillamine, and hydralazine.<sup>28</sup>

Although clinical manifestations of vitamin B<sub>6</sub> deficiency are rare, subclinical deficiency may be common, particularly in the elderly,<sup>28</sup> as up to 23% of people ages 65 to 75 and 40% of those older than 85 have vitamin B<sub>6</sub> deficiency.<sup>30,31</sup>

**Features of vitamin B<sub>6</sub> deficiency**

Vitamin B<sub>6</sub> deficiency is associated with anemia (hypochromic, microcytic, iron-refractory), impaired immune function, seizures, peripheral neuropathy, and glossitis. Experimentally induced deficiency of vitamin B<sub>6</sub> results in periorificial dermatitis within 3 weeks.<sup>32</sup> Intriguingly, multiple studies have shown an inverse correlation between B<sub>6</sub> levels and diverse cancers, including colorectal, pancreatic, and lung cancer.<sup>28</sup>

Given its role in the synthesis of nicotinic acid, vitamin B<sub>6</sub> deficiency results in abnormal levels of B<sub>3</sub>. Thus, vitamin B<sub>6</sub> deficiency may result in a pellagra-like presentation (reviewed in detail below in the discussion of vitamin B<sub>3</sub> deficiency). In this case, giving vitamin B<sub>3</sub> does not result in significant improvement, and this failure helps to establish the diagnosis of vitamin B<sub>6</sub> deficiency.<sup>32</sup> It is believed that



pellagrous lesions in vitamin B<sub>6</sub> deficiency are due to decreased synthesis of proline from ornithine, as suggested by decreased levels of the enzyme ornithine aminotransferase in patients with low vitamin B<sub>6</sub>.<sup>33</sup> Other cutaneous manifestations of vitamin B<sub>6</sub> deficiency include eczema and seborrheic dermatitis.<sup>33</sup>

Vitamin B<sub>6</sub> can be measured in blood and urine. Although these levels only reflect recent intake, plasma values lower than 20 nmol/L are indicative of vitamin B<sub>6</sub> deficiency.<sup>34</sup> Therapeutic oral supplementation of vitamin B<sub>6</sub> is the treatment of choice. Vitamin B<sub>6</sub> treatment is safe, but exposure to high levels of vitamin B<sub>6</sub> may result in photosensitivity and dermatitis.<sup>35</sup>

### ■ VITAMIN B<sub>2</sub> (RIBOFLAVIN) DEFICIENCY

Riboflavin, or vitamin B<sub>2</sub>, is a water-soluble vitamin involved in diverse reduction-oxidation reactions. Its active forms—flavin adenine dinucleotide and flavin mononucleotide—act as electron carriers in the respiratory electron transfer chain, and the former is necessary for the oxidation of fatty acids.<sup>36</sup> The human body does not store riboflavin, and excess intake is excreted in the urine.<sup>36</sup>

Milk, dairy products, and meat are the major dietary sources of vitamin B<sub>2</sub>. Additionally, some colonic bacteria synthesize it and provide an additional source.<sup>36</sup> Patients whose diets are low in dairy and meat products, in particular vegetarians, alcoholics, and the elderly, are at risk of this deficiency. Other populations at risk are pregnant women, lactating women, premature infants, infants exposed to phototherapy for hyperbilirubinemia, and infants of mothers with low vitamin B<sub>2</sub> levels.<sup>36,37</sup>

The RDA for vitamin B<sub>2</sub> is 1.3 mg/day for men and 1.1 mg/day per women, with higher requirements for pregnant and lactating women. Fortunately, the median intake of riboflavin from diet in the United States is 2 mg/day for men and 1.5 mg/day for women.<sup>38</sup>

#### Features of vitamin B<sub>2</sub> deficiency

Features of vitamin B<sub>2</sub> deficiency include angular stomatitis, glossitis, cheilosis, nasolabial dermatitis, and rarely corneal vascularization.<sup>39,40</sup> Dermatitis lesions around the scrotum and labia are common and are in many cases the initial manifestation of vitamin B<sub>2</sub> deficiency.<sup>39,40</sup> Riboflavin deficiency during

development results in muscular, skeletal, and gastrointestinal abnormalities. In adults, riboflavin deficiency is associated with anemia, decreased iron absorption, neurodegeneration, and peripheral neuropathy.<sup>36</sup>

Vitamin B<sub>2</sub> deficiency usually coexists with other deficiencies, and riboflavin is involved in the metabolism of other B vitamins including B<sub>3</sub>, B<sub>6</sub>, B<sub>9</sub> (folate), and B<sub>12</sub>. Thus, the clinical presentation of vitamin B<sub>2</sub> deficiency is similar to that of vitamin B<sub>3</sub> and B<sub>6</sub> deficiency (reviewed above and below) and has been described as *pellagra sine pellagra* (pellagra without pellagra). Moreover, correction of riboflavin deficiency results in increased levels of vitamin B<sub>3</sub> and B<sub>6</sub>.<sup>36</sup>

Vitamin B<sub>2</sub> levels can be measured in the urine and blood.<sup>37</sup> Oral supplementation is safe (up to 60 mg/day) and is the treatment of choice.<sup>36,38</sup> Clearance of lesions within 3 to 5 days of riboflavin supplementation confirms the diagnosis.<sup>40</sup>

### ■ VITAMIN B<sub>3</sub> (NIACIN) DEFICIENCY

Niacin, or vitamin B<sub>3</sub>, is a water-soluble vitamin abundant in meat, eggs, and legumes. It is an essential cofactor for coenzyme I and coenzyme II; therefore, it plays a crucial role in ATP synthesis, glycolysis, and metabolism of fatty acids and amino acids.<sup>41,42</sup>

Most niacin is acquired in the diet, but humans can synthesize it from tryptophan in the presence of vitamin B<sub>6</sub> and thiamine.<sup>42</sup> Thus, a deficiency in tryptophan, vitamin B<sub>6</sub>, or thiamine can also lead to low niacin, and an excess of dietary leucine can interfere with niacin synthesis and result in deficiency.<sup>42</sup>

The RDA for niacin is 6 to 20 mg/day, based on sex and age, with higher requirements for pregnant and lactating women.<sup>38</sup>

#### Pellagra, the clinical manifestation

Pellagra is the clinical manifestation of niacin deficiency, although it is thought that lack of tryptophan, vitamin B<sub>6</sub>, or thiamine may also be required for clinical symptoms to appear.<sup>41</sup>

Sporadic cases of pellagra occur in homeless people, alcoholics, drug abusers, people with anorexia, and food faddists.<sup>41,42</sup> Symptoms typically develop after about 50 days of a niacin-free diet.<sup>41</sup> Pellagra may also develop due to impaired absorption or metabo-

**The four D's of pellagra: dermatitis, dementia, diarrhea, death**

lism, particularly in patients with prolonged diarrhea, colitis, ileitis, hepatic cirrhosis, or Hartnup disease.<sup>42–45</sup> Certain medications, eg, isoniazid, 5-fluorouracil, azathioprine, and 6-mercaptopurine, interfere with niacin synthesis and may induce pellagra in susceptible patients.<sup>42</sup>

The clinical course of pellagra is often described by the four “Ds”: dermatitis, dementia, diarrhea, and, when not corrected, death. Early symptoms of insufficient vitamin B<sub>3</sub> are weakness, fatigue, loss of appetite, depression, and mood changes.<sup>42</sup>

The cutaneous manifestations of pellagra are impressive and include photosensitive eruptions, perineal lesions, and thickened and pigmented skin.<sup>41</sup> Biopsy of affected and unaffected skin in pellagra patients shows abnormal keratinization.

Photosensitivity is an initial manifestation of pellagra.<sup>46</sup> It is believed that vitamin B<sub>3</sub> deficiency results in a lack of urocanic acid, a compound that protects against ultraviolet B damage and accumulation of kynurenic acid, a known phototoxic agent.<sup>47</sup>

The initial stage of acute pellagra can resemble a sunburn on the face, neck, and dorsal extremities<sup>47</sup> that becomes darker with time instead of fading.<sup>46</sup> Sharply demarcated hyperpigmented areas on the arms and legs are known as the “glove” and “boot” of pellagra.<sup>46</sup> Nearly all patients have involvement of the dorsum of the hand.<sup>42</sup> The Casal necklace may be present, a characteristic eruption observed in up to 76% of patients on the front of the

neck in the region of C3–C4.<sup>48</sup>

As the disease progresses, lesions harden and become brittle—hence, the name pellagra, which means “rough skin.” Perineal lesions are also common, along with fissures and ulcerations. Additionally, about a third of pellagra patients have involvement of the lips, tongue, and oral mucosa.<sup>42</sup> Notably, patients with drug-induced or Hartnup-related pellagra do not develop genital, perineal, oral, or hyperkeratotic lesions.<sup>46</sup>

Although untreated pellagra can lead to death in 5 years,<sup>42</sup> the disease responds dramatically to oral nicotinamide (250–500 mg/day), which is preferred over niacin due to the latter’s vasomotor effects.<sup>41</sup> Therapy also includes caloric supplementation, other B vitamins, zinc, and magnesium.<sup>42</sup>

### ■ NUTRITIONAL DEFICIENCIES TEND TO COEXIST

The clinical scenarios presented here emphasize how different nutritional deficiencies can manifest with overlapping features. But nutritional deficiencies, particularly those associated with underlying conditions, tend to coexist rather than occur in isolation.

Although associated with significant morbidity, nutritional deficiencies can be easily addressed, particularly when promptly identified. Careful evaluation of the history and clinical and serologic findings is necessary to correctly diagnose and address these conditions. ■

### ■ REFERENCES

1. Gupta M, Mahajan VK, Mehta KS, Chauhan PS. Zinc therapy in dermatology: a review. *Dermatol Res Pract* 2014; 2014:709152.
2. Kumar P, Lal NR, Mondal AK, Mondal A, Gharami RC, Maiti A. Zinc and skin: a brief summary. *Dermatol Online J* 2012; 18:1.
3. Kiliç I, Ozalp I, Coskun T, et al. The effect of zinc-supplemented bread consumption on school children with asymptomatic zinc deficiency. *J Pediatr Gastroenterol Nutr* 1998; 26:167–171.
4. Küry S, Dréno B, Bézieau S, et al. Identification of SLC39A4, a gene involved in acrodermatitis enteropathica. *Nat Genet* 2002; 31:239–240.
5. Mavarakis E, Fung MA, Lynch PJ, et al. Acrodermatitis enteropathica and an overview of zinc metabolism. *J Am Acad Dermatol* 2007; 56:116–124.
6. Younoszai HD. Clinical zinc deficiency in total parenteral nutrition: zinc supplementation. *JPEN J Parenter Enteral Nutr* 1983; 7:72–74.
7. Muñoz AE, Bartle S, Foster R. Edema, anemia, hypoproteinemia, and acrodermatitis enteropathica: an uncommon initial presentation of cystic fibrosis. *Pediatr Emerg Care* 2004; 20:112–114.
8. Corbo MD, Lam J. Zinc deficiency and its management in the pediatric population: a literature review and proposed etiologic classification. *J Am Acad Dermatol* 2013; 69:616–624.e1.
9. Chhabial S, Dwivedi S, Shukla KK, John PJ, Sharma P. Vitamin C in disease prevention and cure: an overview. *Indian J Clin Biochem* 2013; 28:314–328.
10. Johnston CS. Biomarkers for establishing a tolerable upper intake level for vitamin C. *Nutr Rev* 1999; 57:71–77.
11. Raimann JG, Levin NW, Craig RG, Sirover W, Kotanko P, Handelman G. Is vitamin C intake too low in dialysis patients? *Semin Dial* 2013; 26:1–5.
12. Institute of Medicine (US) Panel on Dietary Antioxidants and Related Compounds. *Dietary reference intakes for vitamin C, vitamin E, selenium, and carotenoids*. Washington, DC: National Academies Press (US); 2000. www.ncbi.nlm.nih.gov/books/NBK225483/. Accessed September 12, 2016.
13. Hirschmann JV, Raugi GJ. Adult scurvy. *J Am Acad Dermatol* 1999; 41:895–906.
14. Barthelemy H, Chouvet B, Cambazard F. Skin and mucosal manifestations in vitamin deficiency. *J Am Acad Dermatol* 1986; 15:1263–1274.
15. Léger D. Scurvy: reemergence of nutritional deficiencies. *Can Fam*



- Physician 2008; 54:1403–1406.
16. Senoo H, Yoshikawa K, Morii M, Miura M, Imai K, Mezaki Y. Hepatic stellate cell (vitamin A-storing cell) and its relative—past, present and future. *Cell Biol Int* 2010; 34:1247–1272.
  17. Saari JC. Vitamin A metabolism in rod and cone visual cycles. *Annu Rev Nutr* 2012; 32:125–145.
  18. Ross AC. Vitamin A and retinoic acid in T cell-related immunity. *Am J Clin Nutr* 2012; 96:1166S–1172S.
  19. King IA, Tabiwo A. The effect of all-trans-retinoic acid on the synthesis of epidermal cell-surface-associated carbohydrates. *Biochem J* 1981; 194:341–351.
  20. Kafi R, Kwak HS, Schumacher WE, et al. Improvement of naturally aged skin with vitamin A (retinol). *Arch Dermatol* 2007; 143:606–612.
  21. Schiltz JR, Lanigan J, Nabial W, Petty B, Birnbaum JE. Retinoic acid induces cyclic changes in epidermal thickness and dermal collagen and glycosaminoglycan biosynthesis rates. *J Invest Dermatol* 1986; 87:663–667.
  22. Ocón J, Cabrejas C, Altemir J, Moros M. Phrynoderma: a rare dermatologic complication of bariatric surgery. *JPN J Parenter Enteral Nutr* 2012; 36:361–364.
  23. Slater GH, Ren CJ, Siegel N, et al. Serum fat-soluble vitamin deficiency and abnormal calcium metabolism after malabsorptive bariatric surgery. *J Gastrointest Surg* 2004; 8:48–55.
  24. Nicholls L. Phrynoderma: a condition due to vitamin deficiency. *Indian Med Gaz* 1933; 68:681–687.
  25. Ragunatha S, Kumar VJ, Murugesh SB. A clinical study of 125 patients with phrynoderma. *Indian J Dermatol* 2011; 56:389–392.
  26. Nakjang Y, Yuttanavivat T. Phrynoderma: a review of 105 cases. *J Dermatol* 1988; 15:531–534.
  27. S R, Kumar V J, S B M, M R, G N, Kapoor M. Therapeutic response of vitamin A, vitamin B complex, essential fatty acids (EFA) and vitamin E in the treatment of phrynoderma: a randomized controlled study. *J Clin Diagn Res* 2014; 8:116–118.
  28. Spinneker A, Sola R, Lemmen V, Castillo MJ, Pietrzik K, González-Gross M. Vitamin B6 status, deficiency and its consequences—an overview. *Nutr Hosp* 2007; 22:7–24.
  29. Lang F, editor. *Encyclopedia of Molecular Mechanisms of Disease*. Heidelberg, Germany: Springer Berlin Heidelberg; 2009:2217–2218. [http://link.springer.com/referenceworkentry/10.1007/978-3-540-29676-8\\_1853](http://link.springer.com/referenceworkentry/10.1007/978-3-540-29676-8_1853). Accessed September 6, 2016.
  30. Herrmann W, Knapp JP. Hyperhomocysteinemia: a new risk factor for degenerative diseases. *Clin Lab* 2002; 48:471–481.
  31. Haller J, Löwik MR, Ferry M, Ferro-Luzzi A. Nutritional status: blood vitamins A, E, B6, B12, folic acid and carotene. Euronut SENECA investigators. *Eur J Clin Nutr* 1991; 45(suppl 3):63–82.
  32. Barthelemy H, Chouvet B, Cambazard F. Skin and mucosal manifestations in vitamin deficiency. *J Am Acad Dermatol* 1986; 15:1263–1274.
  33. Inubushi T, Takasawa T, Tuboi Y, Watanabe N, Aki K, Katunuma N. Changes of glucose metabolism and skin-collagen neogenesis in vitamin B6 deficiency. *Biofactors* 2005; 23:59–67.
  34. Lui A, Lumeng L, Aronoff GR, Li TK. Relationship between body store of vitamin B6 and plasma pyridoxal-P clearance: metabolic balance studies in humans. *J Lab Clin Med* 1985; 106:491–497.
  35. Bajaj AK, Rastogi S, Misra A, Misra K, Bajaj S. Occupational and systemic contact dermatitis with photosensitivity due to vitamin B6. *Contact Dermatitis* 2001; 44:184.
  36. Powers HJ. Riboflavin (vitamin B-2) and health. *Am J Clin Nutr* 2003; 77:1352–1360.
  37. Graham JM, Peerson JM, Haskell MJ, Shrestha RK, Brown KH, Allen LH. Erythrocyte riboflavin for the detection of riboflavin deficiency in pregnant Nepali women. *Clin Chem* 2005; 51:2162–2165.
  38. Institute of Medicine (US) Standing Committee on the Scientific Evaluation of Dietary Reference Intakes and Its Panel on Folate, Other B Vitamins, and Choline. *Dietary Reference Intakes for Thiamin, Riboflavin, Niacin, Vitamin B6, Folate, Vitamin B12, Pantothenic Acid, Biotin, and Choline*. Washington, DC: National Academies Press (US); 1998. [www.ncbi.nlm.nih.gov/books/NBK114310/](http://www.ncbi.nlm.nih.gov/books/NBK114310/). Accessed September 6, 2016.
  39. Ryan AS, Goldsmith LA. Nutrition and the skin. *Clin Dermatol* 1996; 14:389–406.
  40. Roe DA. Riboflavin deficiency: mucocutaneous signs of acute and chronic deficiency. *Semin Dermatol* 1991; 10:293–295.
  41. Karthikeyan K, Thappa DM. Pellagra and skin. *Int J Dermatol* 2002; 41:476–481.
  42. Hegyi J, Schwartz RA, Hegyi V. Pellagra: dermatitis, dementia, and diarrhea. *Int J Dermatol* 2004; 43:1–5.
  43. Armstrong JR. Pellagra associated with Crohn's disease. *Lancet* 1952; 2:1253–1254.
  44. Oakley A, Wallace J. Hartnup disease presenting in an adult. *Clin Exp Dermatol* 1994; 19:407–408.
  45. Lu JY, Yu CL, Wu MZ. Pellagra in an immunocompetent patient with cytomegalovirus colitis. *Am J Gastroenterol* 2001; 96:932–934.
  46. Wan P, Moat S, Anstey A. Pellagra: a review with emphasis on photosensitivity. *Br J Dermatol* 2011; 164:1188–1200.
  47. Hendricks WM. Pellagra and pellagralike dermatoses: etiology, differential diagnosis, dermatopathology, and treatment. *Semin Dermatol* 1991; 10:282–292.
  48. Malfait P, Moren A, Dillon JC, et al. An outbreak of pellagra related to changes in dietary niacin among Mozambican refugees in Malawi. *Int J Epidemiol* 1993; 22:504–511.

ADDRESS: Natasha Atanaskova Mesinkovska, MD, PhD, Department of Dermatology and Dermatopathology, University of California Irvine, Gottschalk Medical Plaza, 1 Medical Plaza Drive, Irvine, CA 92697; [natashadermatology@gmail.com](mailto:natashadermatology@gmail.com)

## CORRECTION

### Anemia of chronic kidney disease

(AUGUST 2016)

The article “Anemia of chronic kidney disease: Treat it, but not too aggressively” by Drs. Georges Nakhoul and James F. Simon (*Cleve Clin J Med* 2016; 83:613–624) contained a typographical error. In **Table 2**, the

target ferritin level in chronic kidney disease is given as greater than 100 ng/dL, and for end-stage renal disease 200 to 1,200 ng/dL. Ferritin levels are measured in ng/mL, not ng/dL.